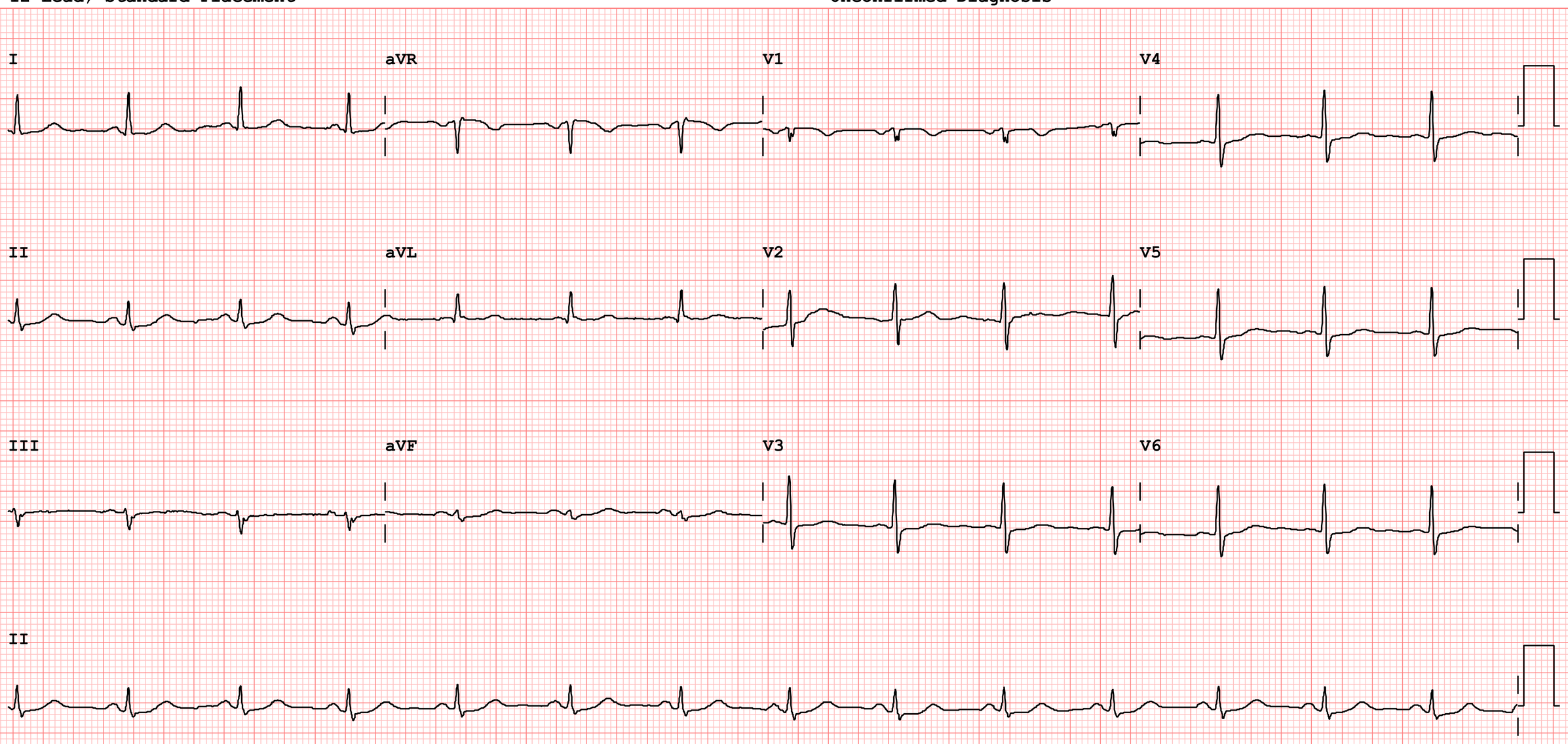
BANDA LEELA 02/02/2024 12:22:46

57 Years Female SRINIVASA HEART CENTRE,HNK,WGL.

Rate	83	. SINUS RHYTHM.....normal P axis, V-rate 50- 99
RR	723	. ABNORMAL R-WAVE PROGRESSION, EARLY TRANSITION.....QRS area>0 in V2
PR	123	. BORDERLINE REPOLARIZATION ABNORMALITY.....ST dep & abnormal T
QRSD	85	. BASELINE WANDER IN LEAD(S) V3,V4,V5,V6
QT	363	
QTcB	427	
QTcF	404	
--AXIS--		
P	47	
QRS	0	
T	34	

- BORDERLINE ECG -

12 Lead; Standard Placement Unconfirmed Diagnosis



Device: Speed: 25 mm/sec Limb: 10 mm/mV Chest: 10.0 mm/mV F 60~ 0.15-150 Hz 100B CL P?